Mammalian ovary

medulla

mesovarium

Blood vesicle



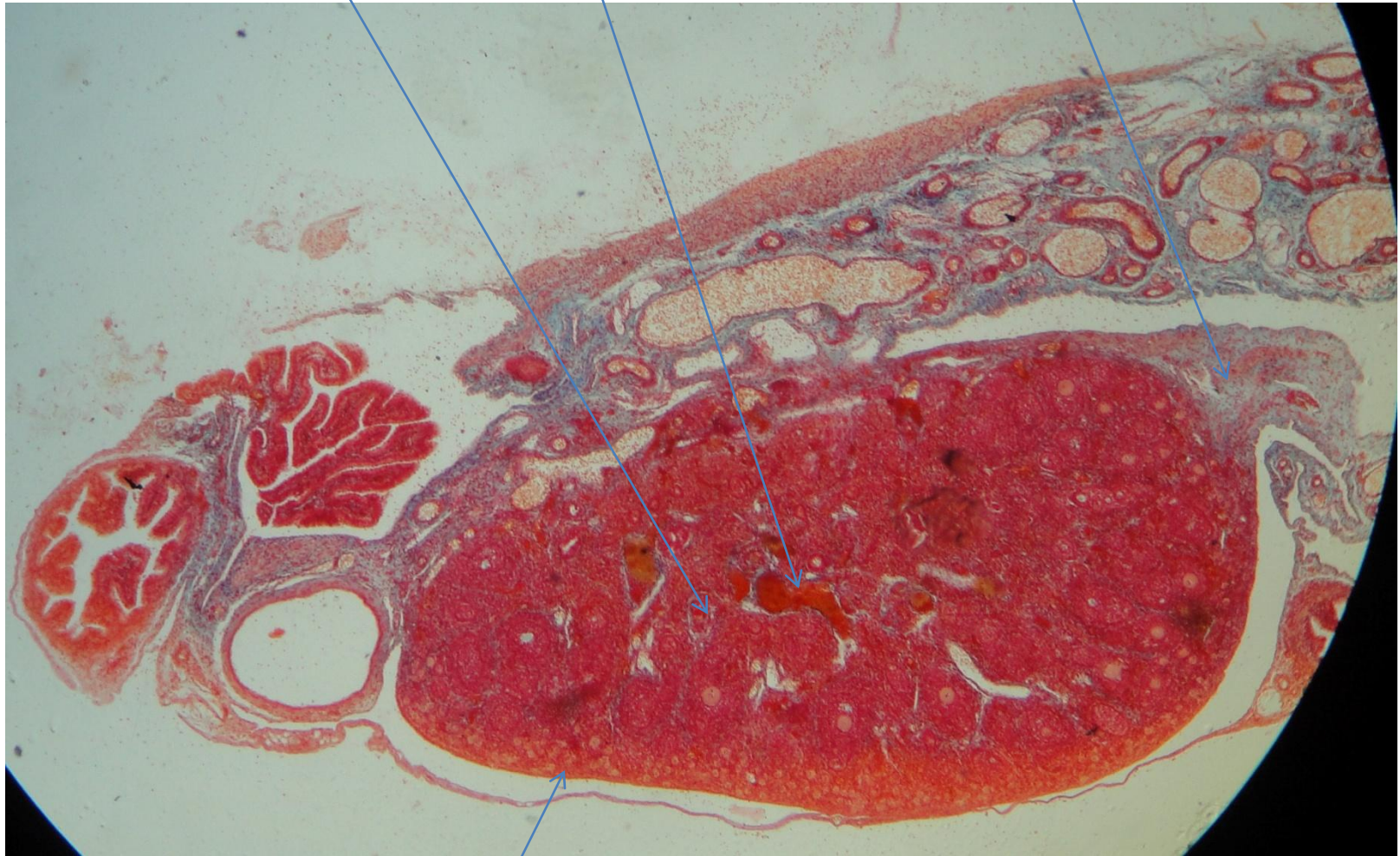

Tunica albuginea

Blood vesicle

mesovarium



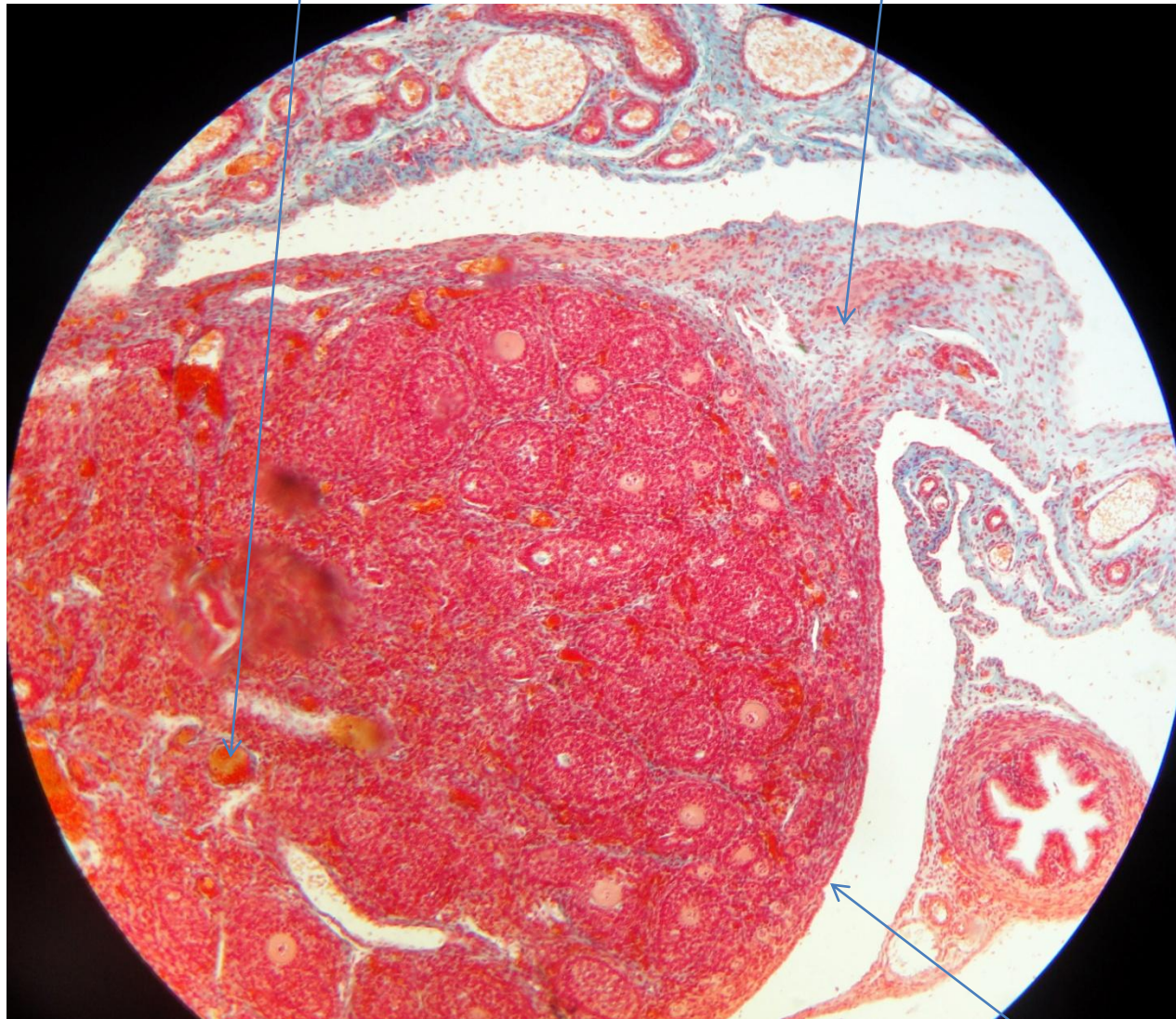

Tunica albuginea



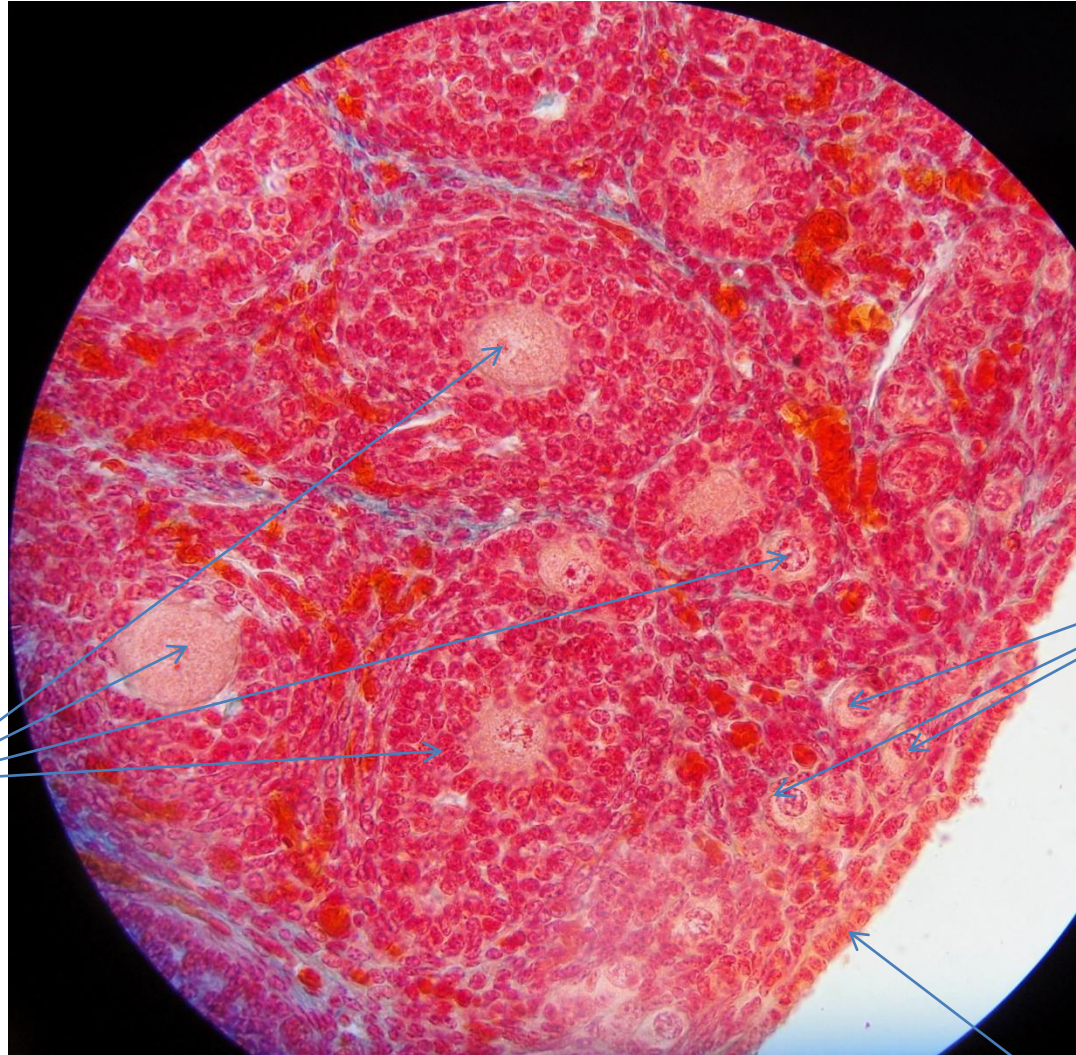

Primary follicle
(primary oocyte)

Primordial follicle
(primary oocyte)

Tunica albuginea

Tunica albuginea

Primordial follicle
(primary oocyte)



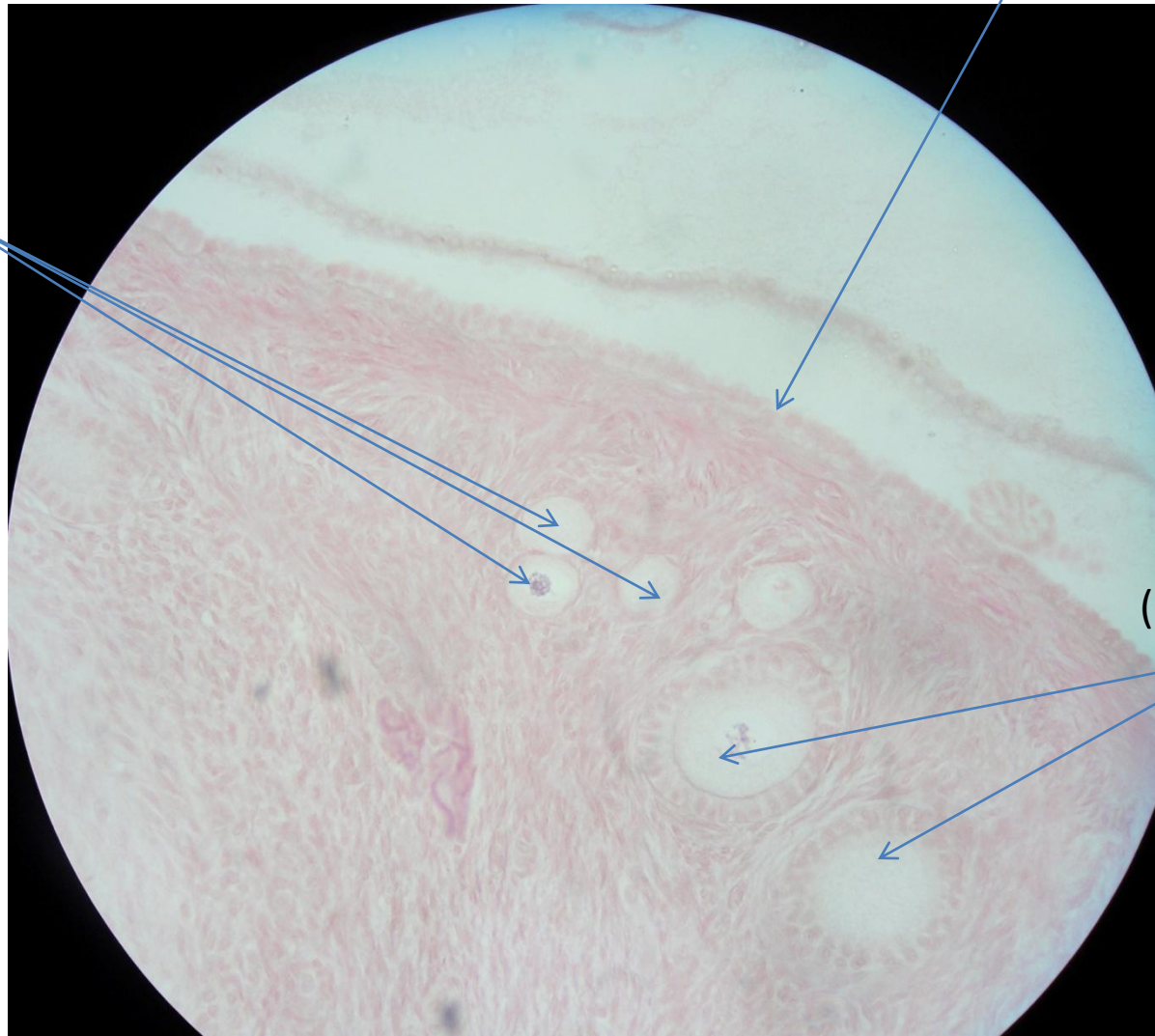

Primary follicle
(primary oocyte)

Primordial follicle
(primary oocyte)

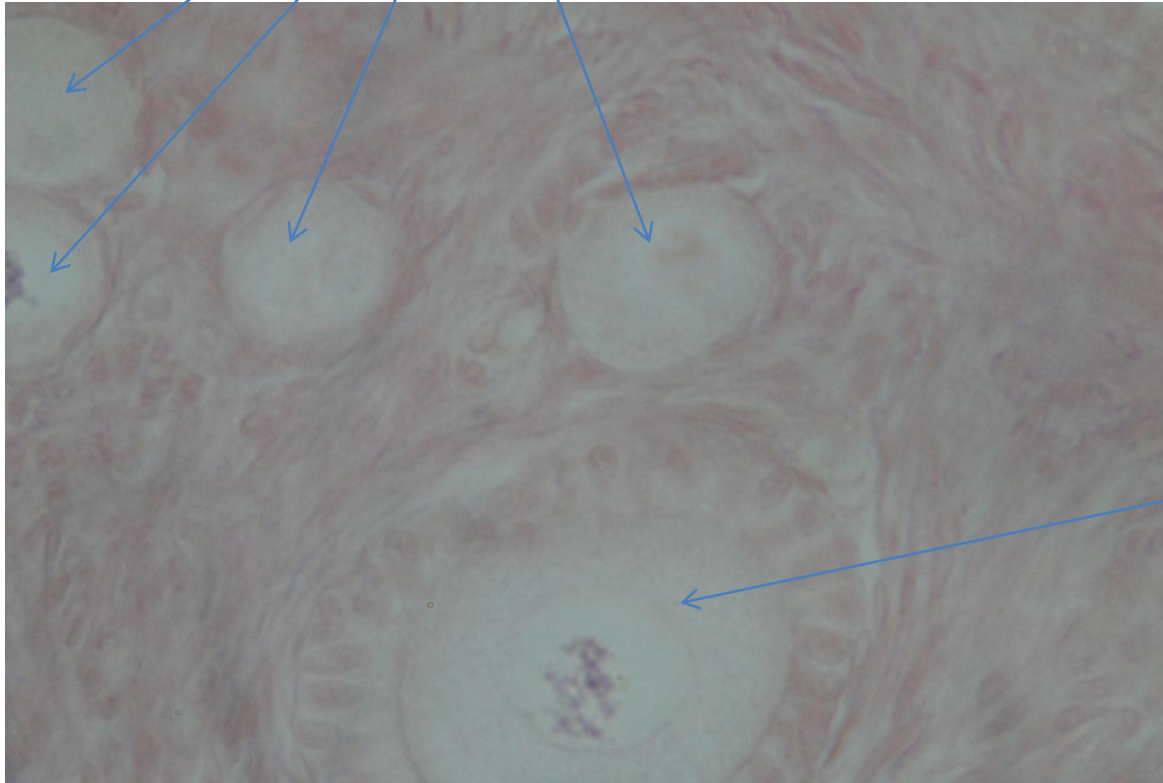

Primary follicle
(primary oocyte)

Secondary follicle
(primary oocyte)

antrum



Follicular cells





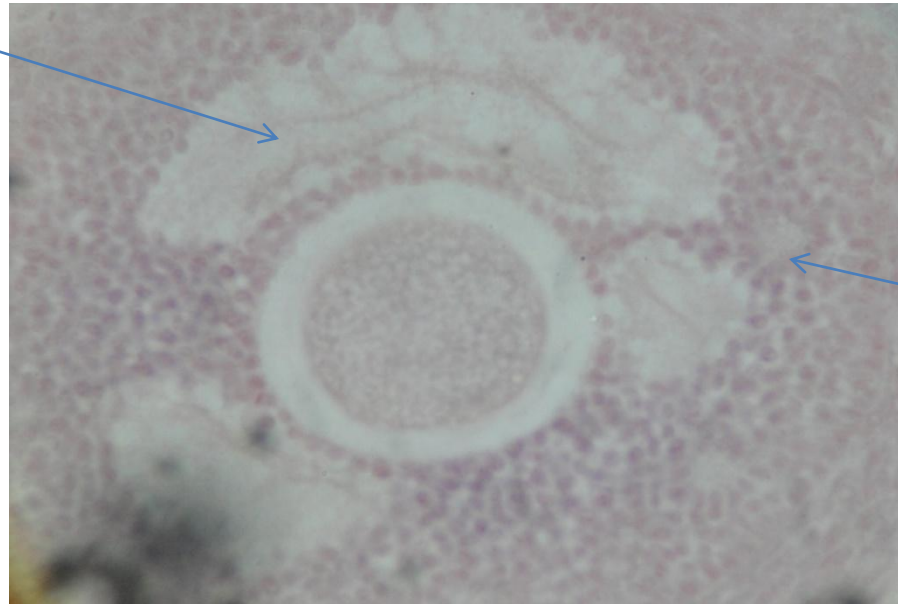

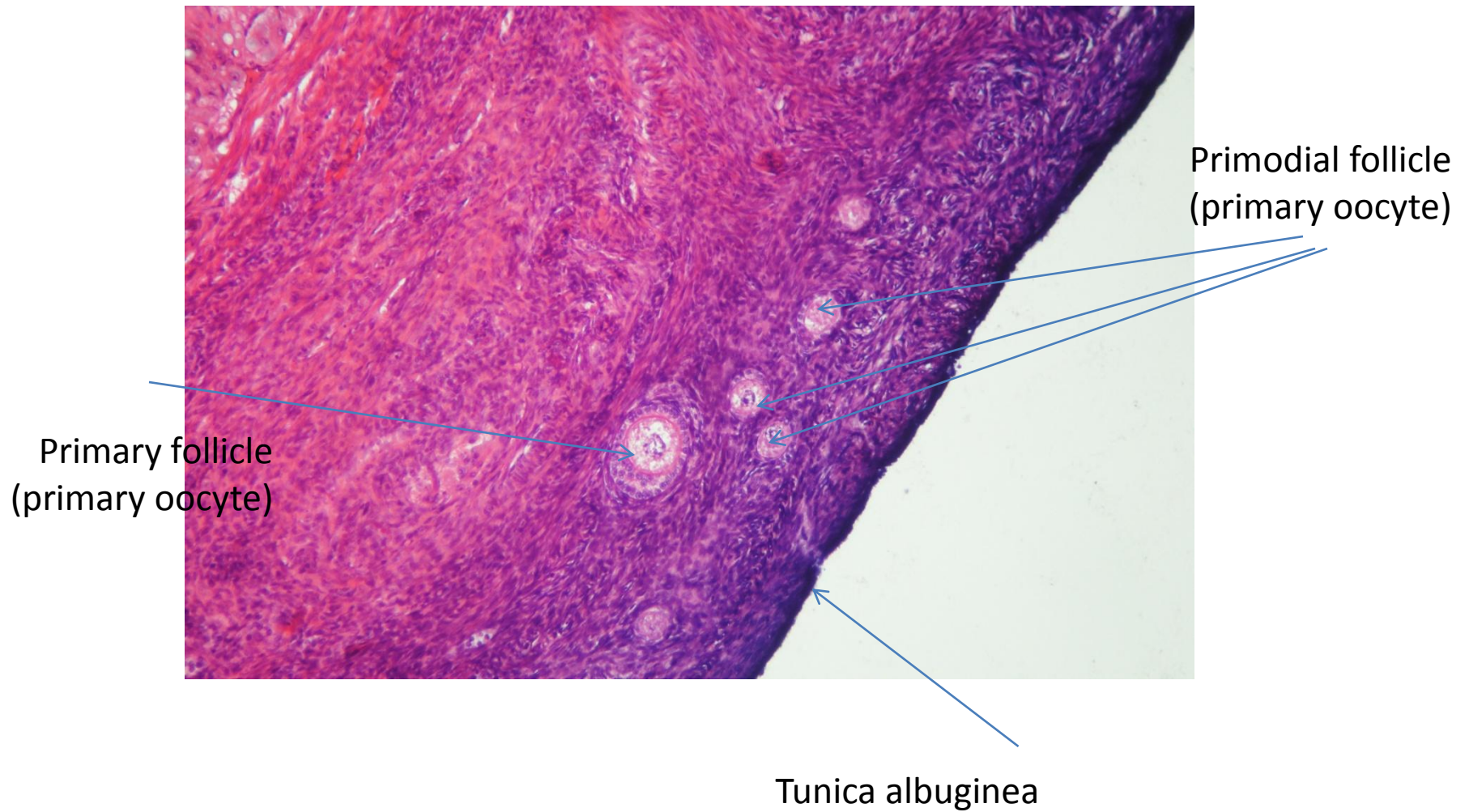

Graafian follicle

Follicular cells

antrum

Secondary
oocyte

Zona
pelucida

Corona radiata

Cumulus oophorus

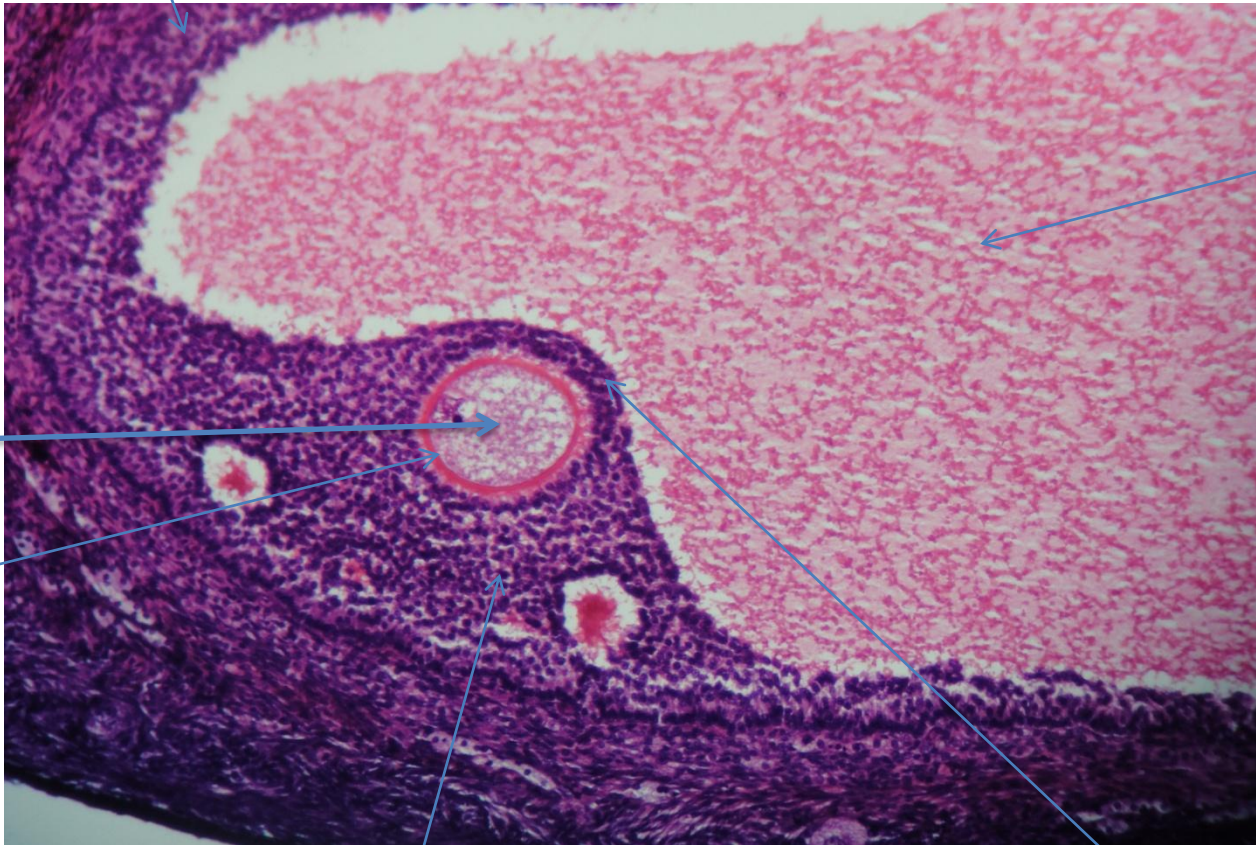

Avian ovary

stroma



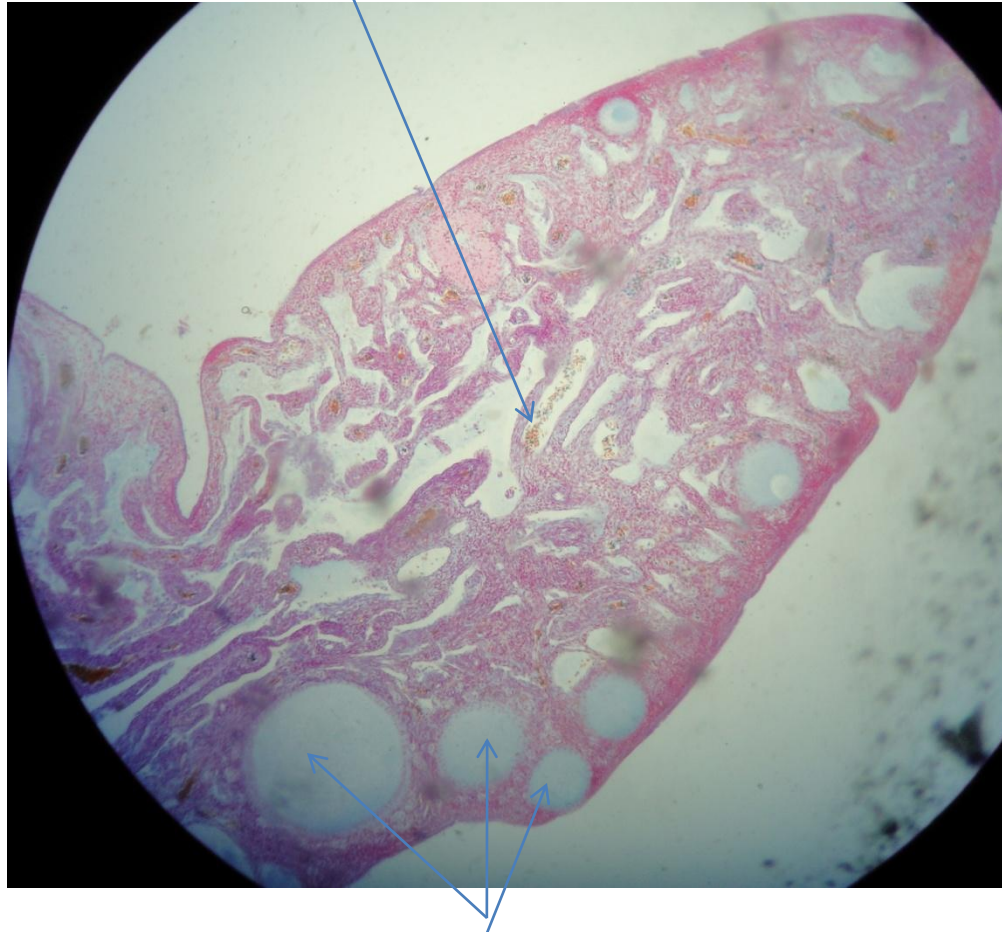

Primary oocyte





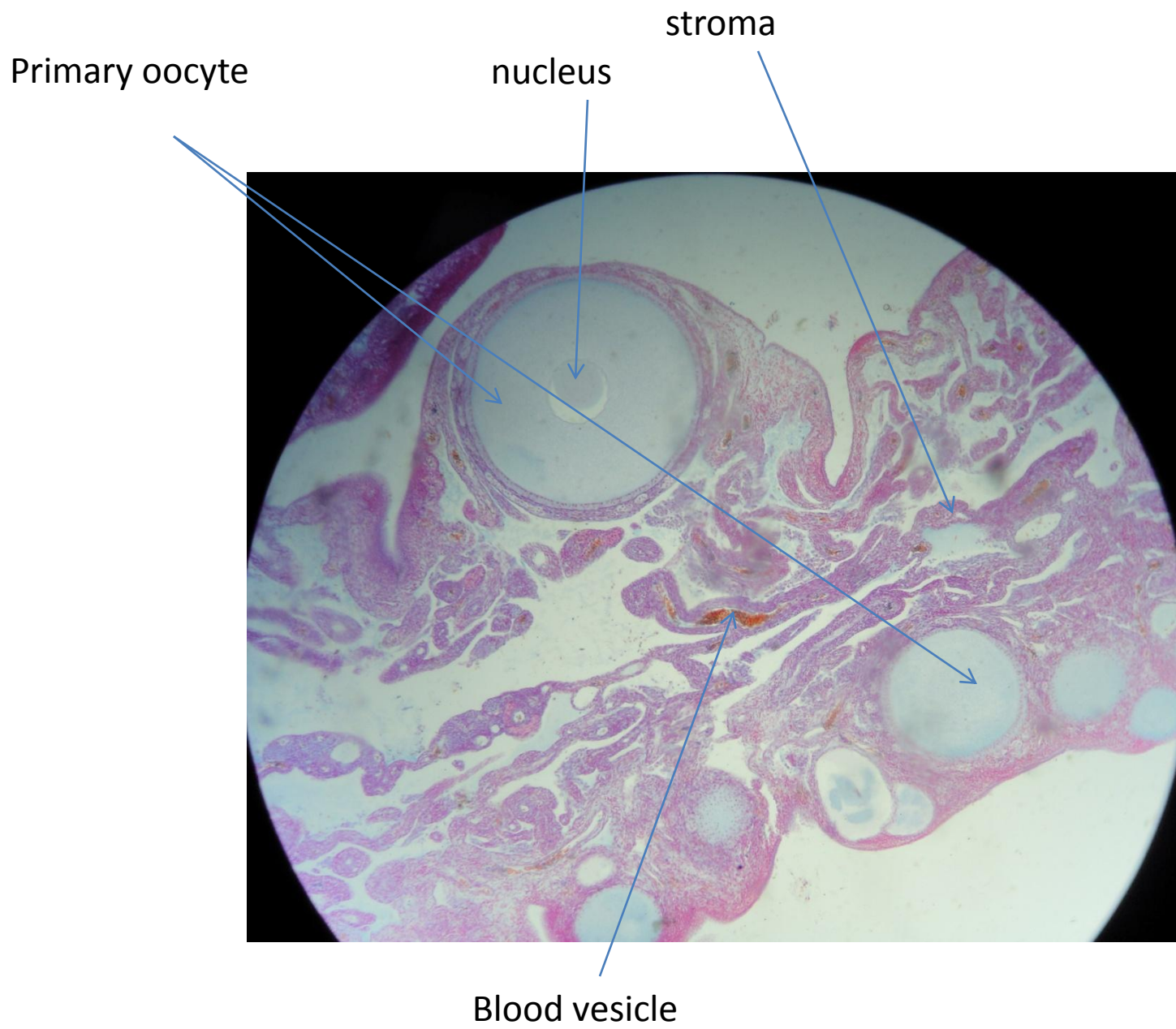

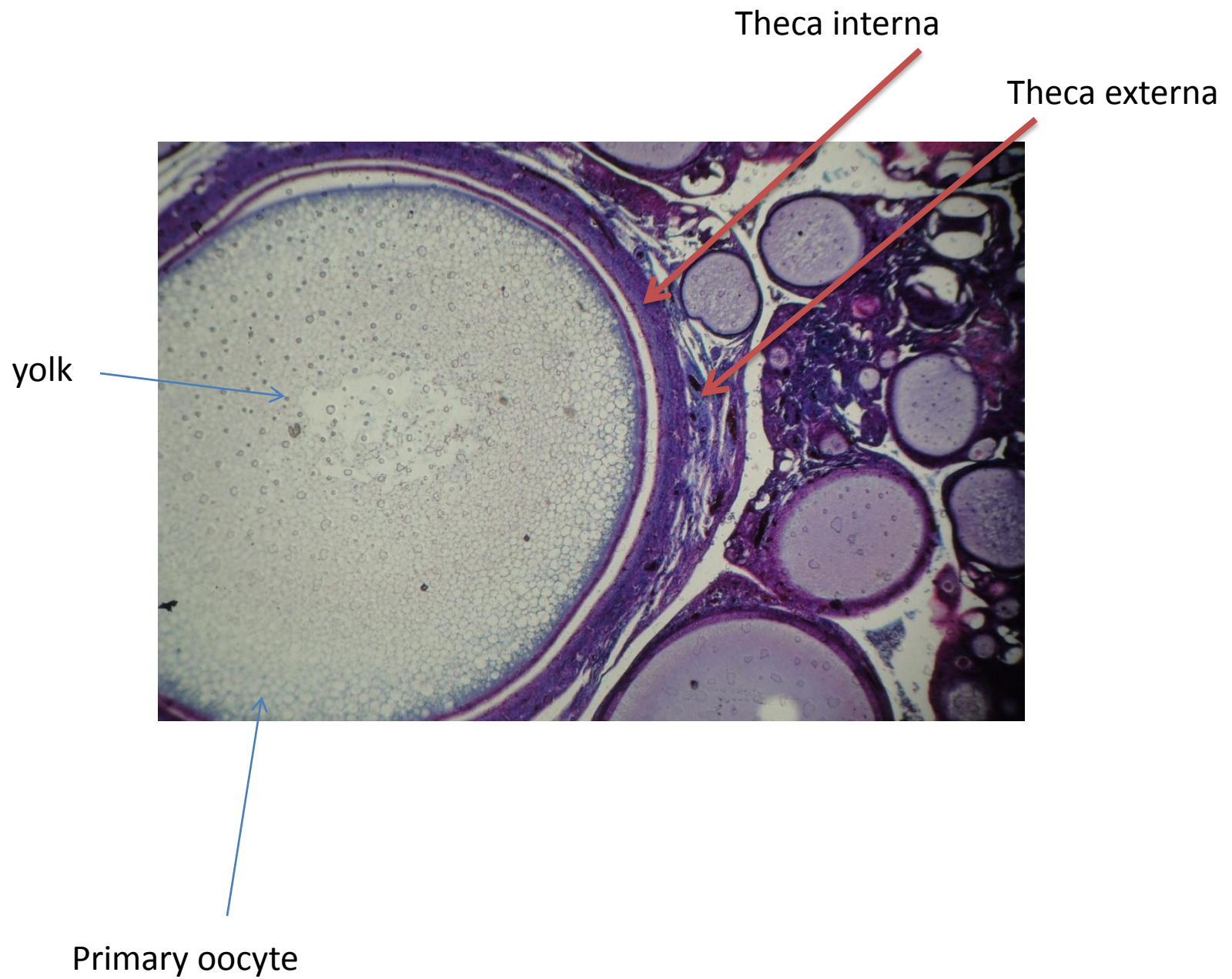

Frog ovary

Primary oocyte



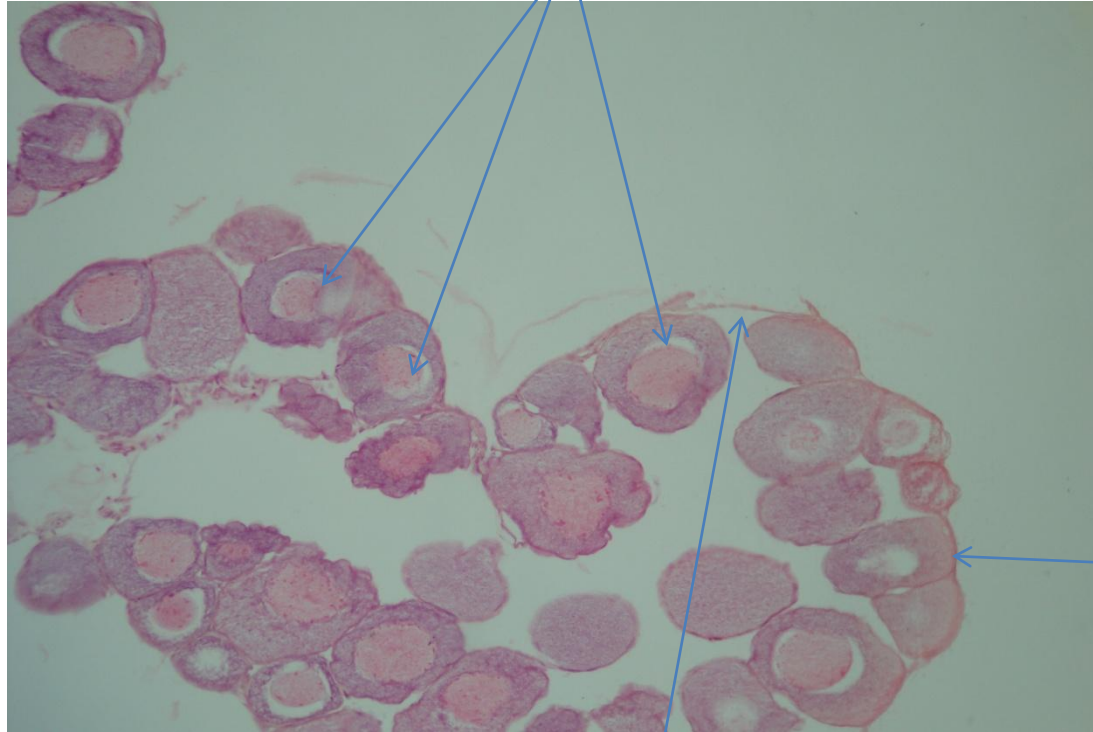

Theca externa

Theca interna

Primary oocyte



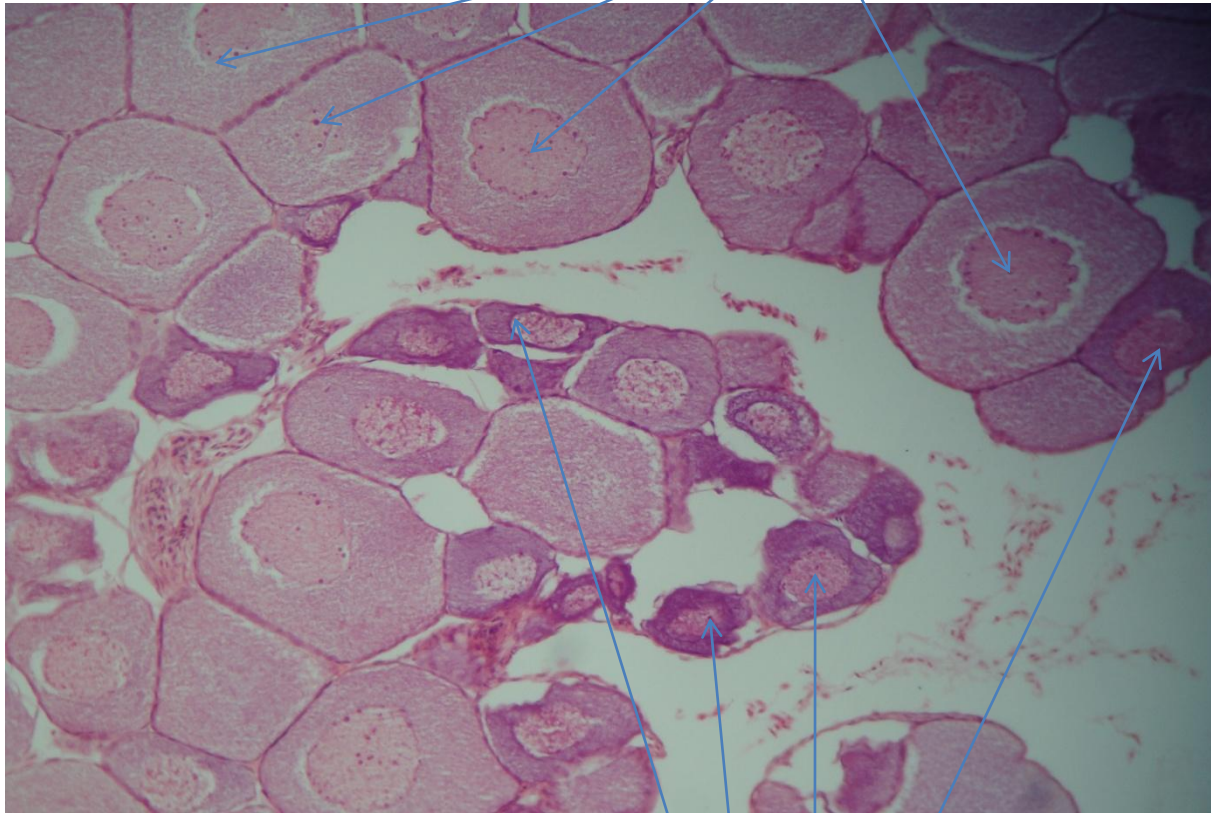

Pigment cell

Follicular cells

yolk



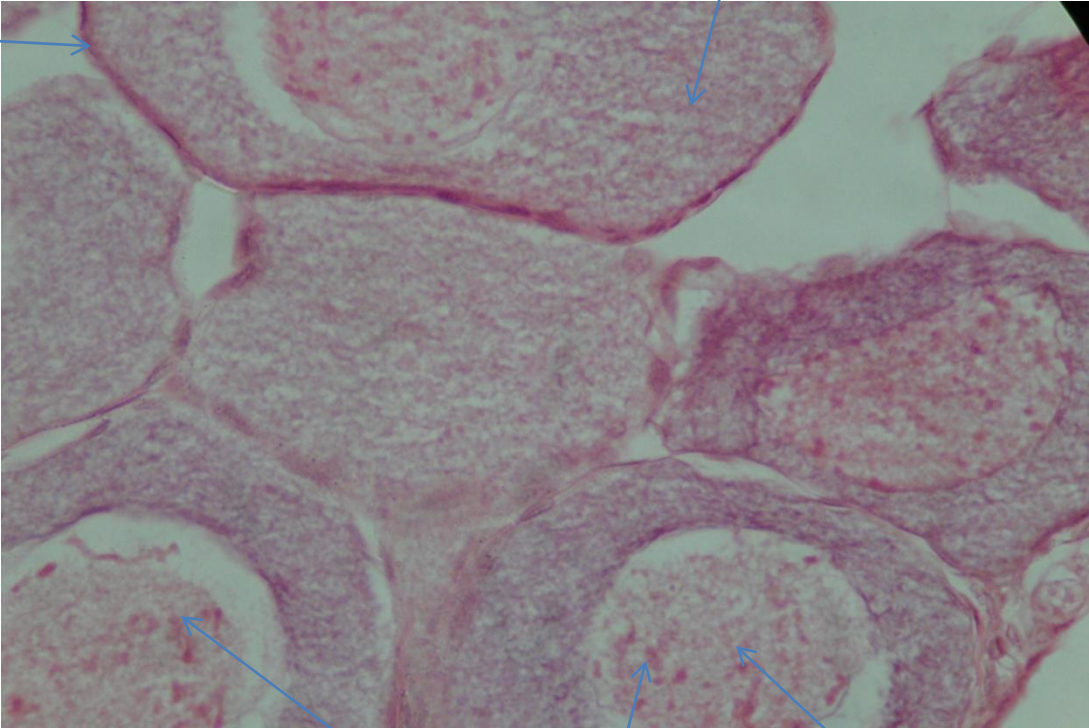

Primary oocyte

nuclei