



33 hour in check embryo

telensephalon

proamnion

diensephalon

mesansepalon

metensephalon

heart

mylensephalon

Spinal chord

Vetilline vein



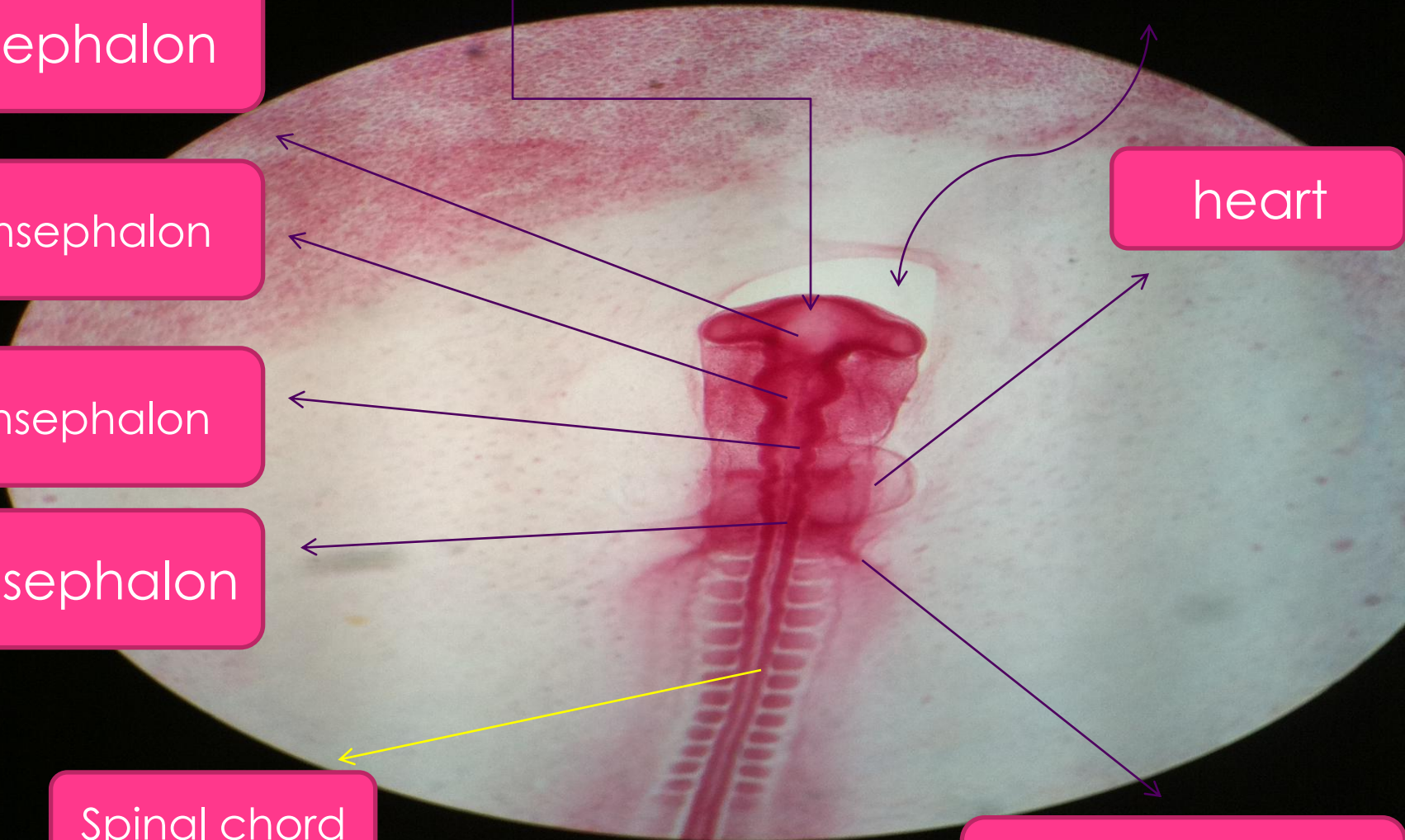

somaites

Nephrogenic
mesoderm

Lateral plate
mesoderm

Primitive
streak

Anterior intestinal
port

Unsegmented somites mesoderm



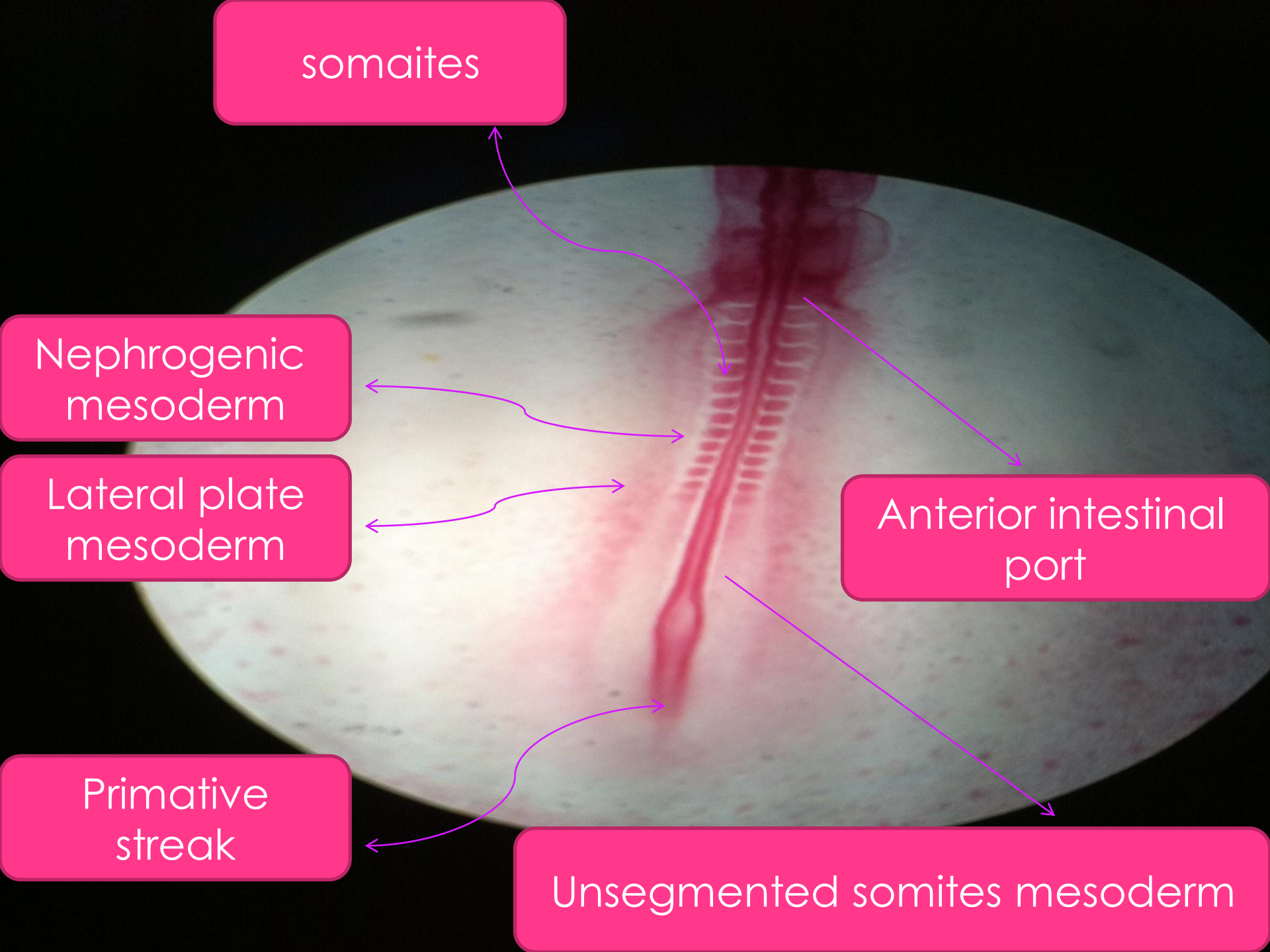

Thank you ^__^

- الطالبة : نجوى عبد العزيز
- أستاذة : سوزان الحربي